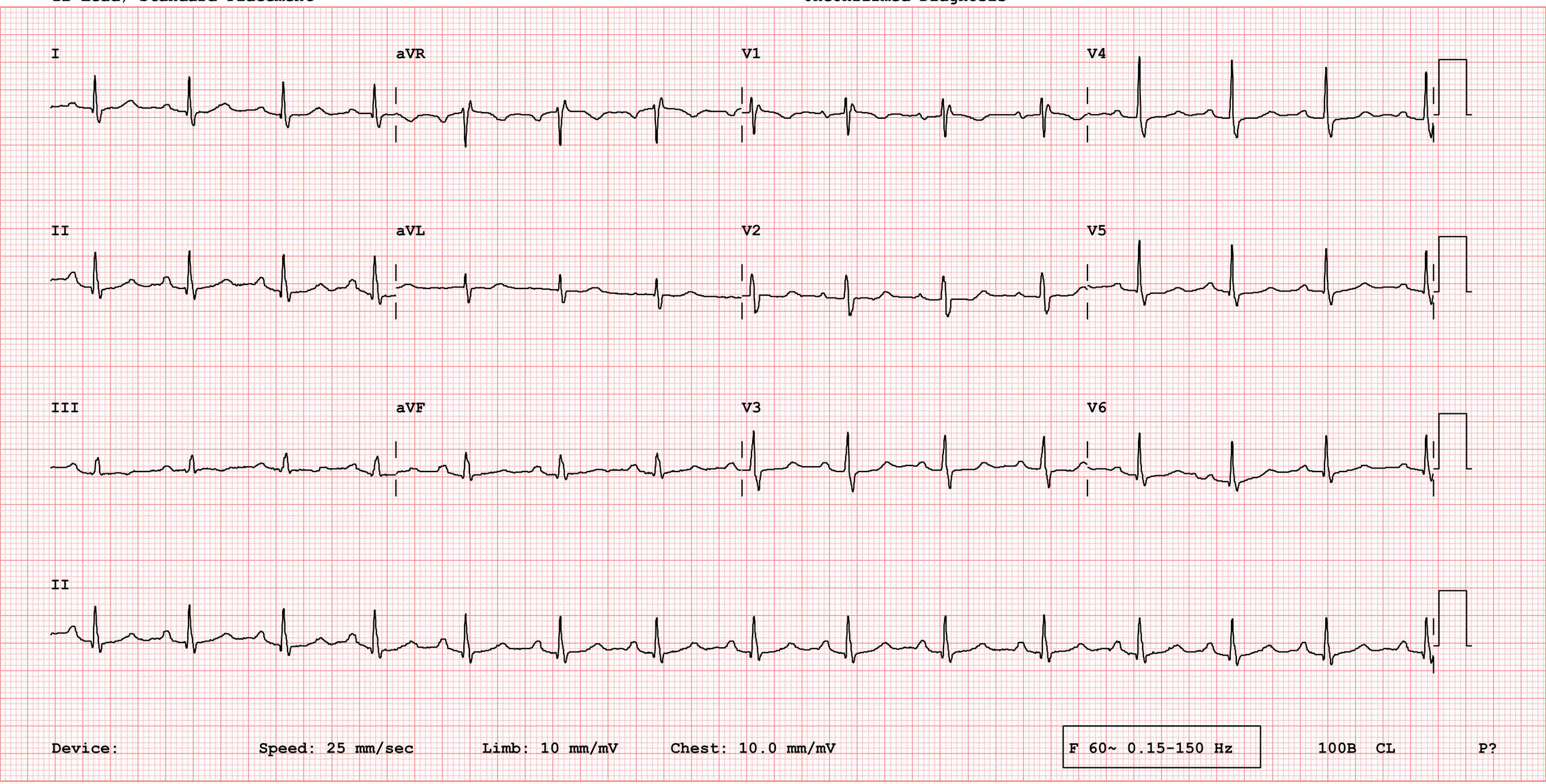
PALLE VIJAYA 27/06/2022 10:32:57

50 Years Female SRINIVASA HEART CENTRE,HNK,WGL.

Rate	88	. SINUS RHYTHM.....normal P axis, V-rate 50- 99	
RR	682	. RSR' IN V1 OR V2, RIGHT VCD OR RVH.....QRS area positive & R' V1/V2	
PR	180		
QRSD	98		
QT	378		
QTcB	458		
QTcF	429		
--AXIS--			
P	65		
QRS	80	- OTHERWISE NORMAL ECG -	
T	25		

12 Lead; Standard Placement Unconfirmed Diagnosis



Device: Speed: 25 mm/sec Limb: 10 mm/mV Chest: 10.0 mm/mV F 60~ 0.15-150 Hz 100B CL P?